

**VETGOLD CASE REPORT:**

**Case # 1:**

**Patient:** Name: “Trixi”                    **Breed:** Female Terrier cross.

**Condition:**     Inflamed Inter digital Cyst on Front Foot

**Symptoms:**     Chronic, pain licking & discomfort

**Treatment:**     Treated previously with Antibiotics & Anti-inflammatories.

Treatment with VETGOLD twice daily for 2 weeks

**Date:**

Nov 7 - presentation



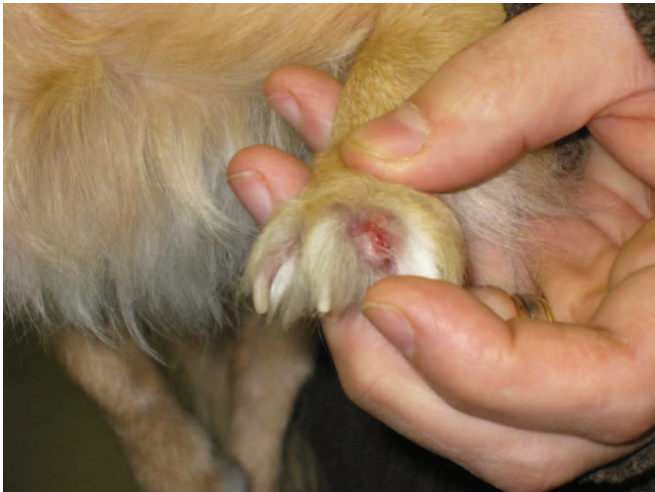

Nov 14 - on VetGold, twice daily, for 7 days



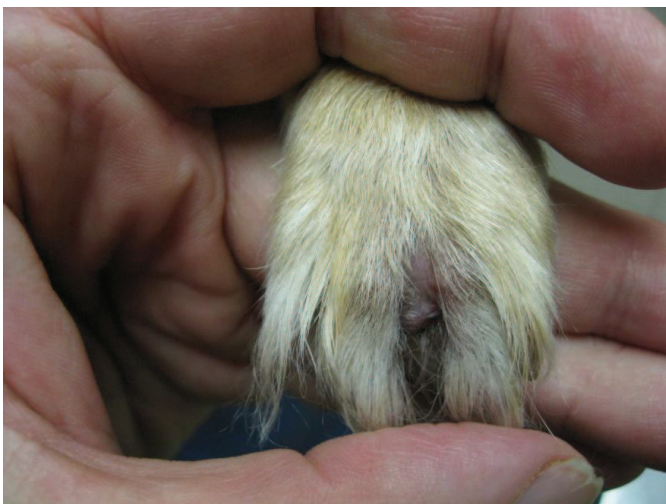

Nov 23 - on VetGold, twice daily, for 14 days



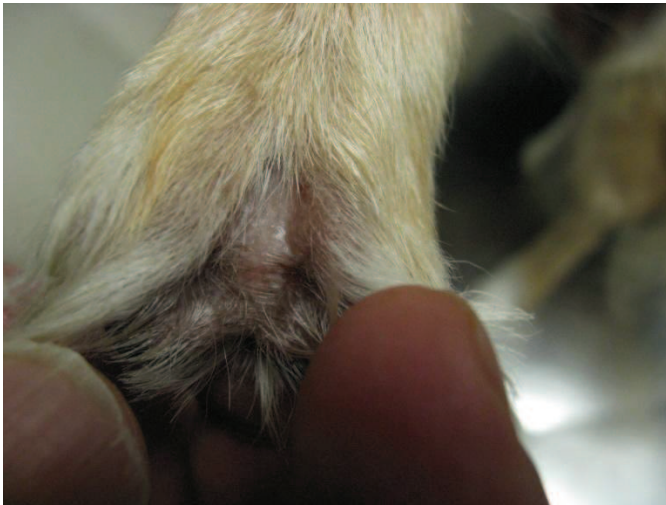

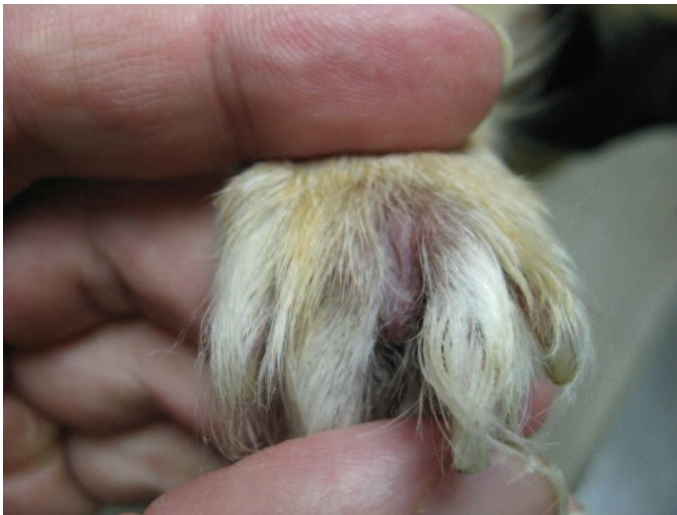

**Results:** Complete healing of inter digital cyst.

Increased comfort for patient.

Avoided possible Surgery.

Dr Mark Teeger BSc BVsc

Dr Mike Cormier DVM

Mr Bruce Wulfsohn

NVP Canada